



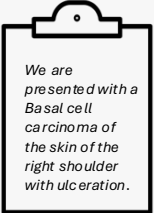


Whole-Slide Image



We are presented with a Basal cell carcinoma of the skin of the right shoulder with ulceration.

Reference Report

