

input MRI slice

ground truth label

sign w/ stop grad

ours (BinaryFormer)

CrossModa

vestibular schwannoma



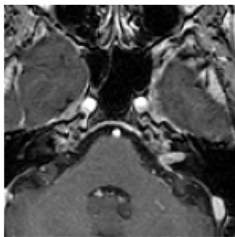

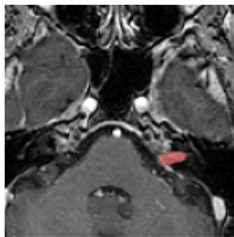

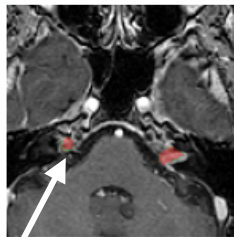

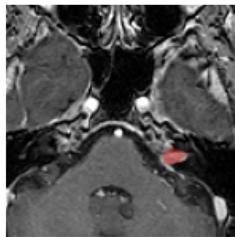

Spine

vertebrae and discs

